

Golden Crystals of the Retina: Understanding Hard Exudates

Anusha Chawla*, Shivani Chaturvedi, Sandeep Saxena

Department of Ophthalmology, King George Medical College, Lucknow, Uttar Pradesh, India.

Abstract

This review provides valuable insights into hard exudates (HEs), which serve as important markers of various retinal pathologies and are closely linked to visual prognosis. Understanding their common mimics is essential for accurate identification and differentiation, as this plays a crucial role in the diagnosis and management of a broad spectrum of retinal and systemic diseases. Early detection using advanced imaging techniques, combined with timely and targeted therapeutic interventions, is vital for preventing vision loss. Ongoing research into the pathophysiology and treatment of HEs will continue to improve clinical outcomes and preserve visual function.

Keywords: Hard exudates, Retinal pathologies, Visual prognosis, Advanced imaging techniques.

INTRODUCTION

Hard exudates (HEs) consist of extravasated lipid and lipoprotein deposits, presenting as white, yellowish, or waxy spots over the retina.^{1,3} They can be correlated clinically as a pathological finding to various diseases, the most common one being diabetes mellitus (DM).¹ This article explores the pathophysiology, underlying mechanisms, detection, management, and differential diagnosis of HEs (Table 1).

PATHOPHYSIOLOGY

Exudates appear as waxy plaques that are typically yellow or sometimes white. HEs are an accumulation of lipid-laden macrophages and are referred to as waxy or hard exudates due to their seemingly solid appearance. The formation of microaneurysms, which are dilations in the retinal capillaries, enables the leakage of plasma, lipids and proteinaceous material, such as fibrinogen and albumin, from the blood vessels into the retinal tissue, typically into the outer plexiform layer (OPL) of the retina.¹⁻³ Visual impairment has been correlated with the deposition of foveal hard exudates, primarily because they cause degeneration of both photoreceptors and neuronal elements within the OPL.¹

CLINICAL SIGNIFICANCE

Indicator of Retinal Dysfunction

Retinal sensitivity in areas containing HEs is notably reduced compared to regions without them.^{1,2,8} However, there is no meaningful correlation between the size of the HE plaques and the level of retinal sensitivity measured over those lesions.¹

Association with Diabetic Macular Edema (DME)

DME is a major contributor to vision loss globally.^{1,4} HE can be considered the hallmark feature of DM; additional lesions such as white cotton-wool spots—caused by vessel occlusion—and various types of hemorrhages may also be observed. However, HEs are among the most common and earliest signs to appear, making them a key indicator in the early detection of diabetic retinopathy.^{2,5,6,8}

Address for correspondence: Anusha Chawla

Department of Ophthalmology, King George Medical College, Lucknow, Uttar Pradesh, India.

E-mail: anusha060100@gmail.com



UP JOURNAL OF OPHTHALMOLOGY

An Official Journal of Uttar Pradesh State Ophthalmological Society,
UPSOS (Northern Ophthalmological Society, NOS)

p-ISSN: 2250-1916

DOI: 10.56692/upjo.2025130206

© UPJO, 2025 Open Access This article is licensed under a Creative Commons Attribution 4.0 International License, which permits use, sharing, adaptation, distribution and reproduction in any medium or format, as long as you give appropriate credit to the original author(s) and the source, provide a link to the Creative Commons licence, and indicate if changes were made. The images or other third party material in this article are included in the article's Creative Commons licence, unless indicated otherwise in a credit line to the material. If material is not included in the article's Creative Commons licence and your intended use is not permitted by statutory regulation or exceeds the permitted use, you will need to obtain permission directly from the copyright holder. To view a copy of this licence, visit <https://creativecommons.org/licenses/by-nc-sa/4.0/>.

How to cite this article: Chawla A, Chaturvedi S, Saxena S. Golden Crystals of the Retina: Understanding Hard Exudates UP Journal of Ophthalmology. 2025;13(2): 66-70.

Received: 25-06-25, **Accepted:** 13-07-25, **Published:** 26-08-25

Table 1: Differential diagnosis table for hard exudates

Condition	Pathophysiology/Mechanism	Key clinical features
Diabetic retinopathy (DR) (1,3) (Figs 2 and 3)	Vascular leakage due to endothelial dysfunction in retinal capillaries. Lipid exudation forms hard exudates.	Retinal microaneurysms, hemorrhages, and macular edema. Hard exudates often seen in non-proliferative stages.
Hypertensive retinopathy (3) (Figs 4 and 5)	Chronic high blood pressure leads to damage of retinal vessels, causing leakage of lipids and proteins.	Retinal arteriolar narrowing, flame-shaped hemorrhages, cotton wool spots, and hard exudates.
Retinal vein occlusion (RVO) (2) (Figs 6 and 7)	Vascular occlusion leads to retinal ischemia and leakage of exudates into the macula.	Dilated retinal veins, retinal hemorrhages, macular edema, and hard exudates.
Eales Disease (14) (Figs 8 and 9)	Vasculitis and leakage	Peripheral with posterior spillover of hard exudates
Coats' disease (3,9) (Fig. 10)	Capillary leakage and retinal telangiectasia in the retina lead to lipid deposition and hard exudates.	Retinal telangiectasia, fusiform aneurysms, and hard exudates
Essential hypercholesterolemic xanthomatosis	Elevated serum lipid levels cause lipid deposition in retinal vessels, resulting in hard exudates.	Systemic hyperlipidemia, often with diabetes, showing hard exudates in the retina.
Inherited retinal dystrophies	Genetic mutations lead to abnormal retinal structure and function, potentially causing exudative maculopathy.	Retinal degeneration, bony spicule pigmentation, and macular exudates in advanced stages.

Potential for subretinal fibrosis

The quantity of HE correlates with the risk of the development of subretinal fibrosis, which is one of the most dreaded sequelae of diabetic retinopathy.¹

Correlation with systemic factors

The severity of HE is significantly linked to dyslipidemia and poor glycemic control. Additionally, a longer duration of diabetes is significantly correlated with this finding. The elevated lipid subclasses associated with HE include triglycerides (TGs), ceramides (Cers), and N-acyl ethanolamines (NAEs). In terms of metabolites, patients with HEs exhibited reduced serum levels of methionine and taurine.^{4,8}

Investigations

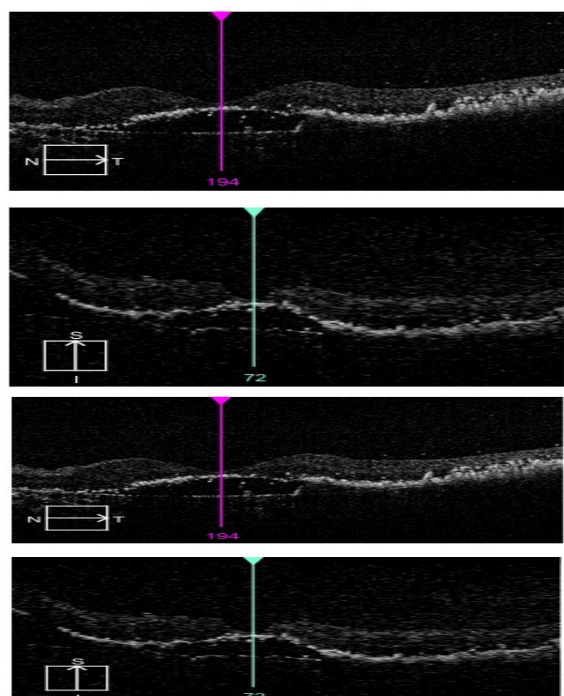

Figure 1: On SD-OCT cross-sectional analysis, a case of DME may highlight microaneurysms, HEs, hyperreflective foci

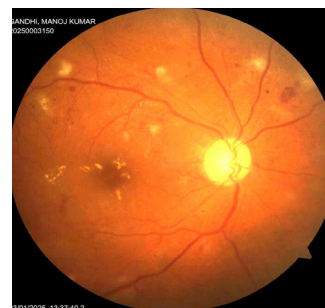

Figure 2: Hard exudates in macula in non-proliferative diabetic retinopathy



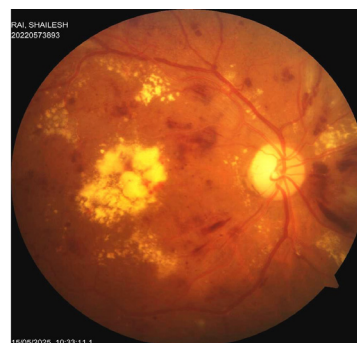

Figure 3: Macular hard exudates in proliferative diabetic retinopathy

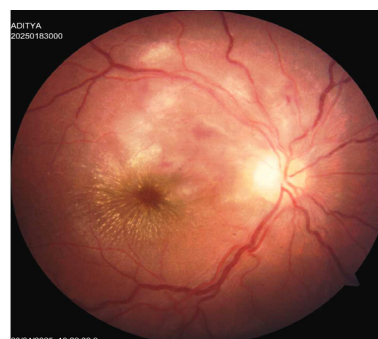

Figure 4: Macular star in hypertensive retinopathy

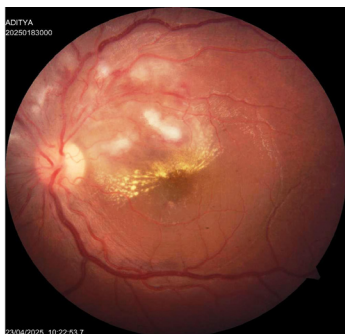

Figure 5: Macular fan in hypertensive retinopathy



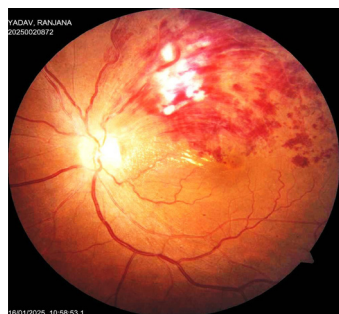

Figure 6: Hard exudates in branch retinal vein occlusion

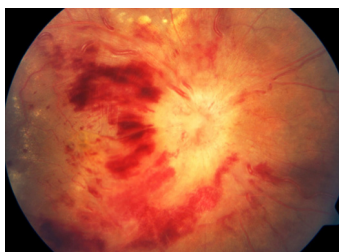

Figure 7: Hard exudates in central retinal vein occlusion



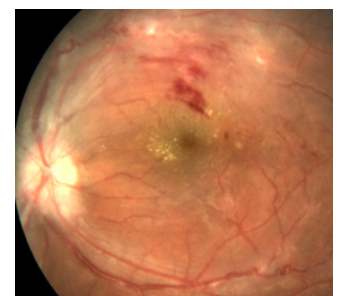

Figure 8: Hard exudates in inflammatory stage of Eales' disease (stage Ib)



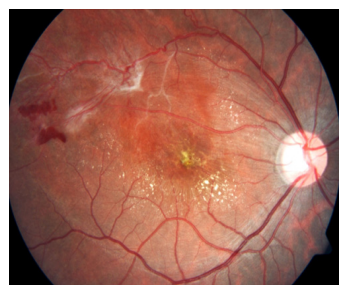

Figure 9: Hard exudates in proliferative stage of Eales' disease (stage IIIa)

Table 2: Hard exudates look-alikes

Condition	Description	Key Differentiating Features
Drusens	Extracellular deposits that form between the retinal pigment epithelium and Bruch's membrane.	Situated beneath the RPE and appear as dome-like elevations on OCT imaging, without the bright, reflective quality of hard exudates
Cotton wool spots	Small, white retinal lesions represent areas of retinal infarction.	Appear as fluffy, white lesions with indistinct borders; located in the retinal nerve fiber layer.
Chorioretinitis	Inflammation of the choroid and retina, often due to infection or autoimmune disease.	Presents with multiple, yellow-white lesions; associated with systemic inflammatory signs.

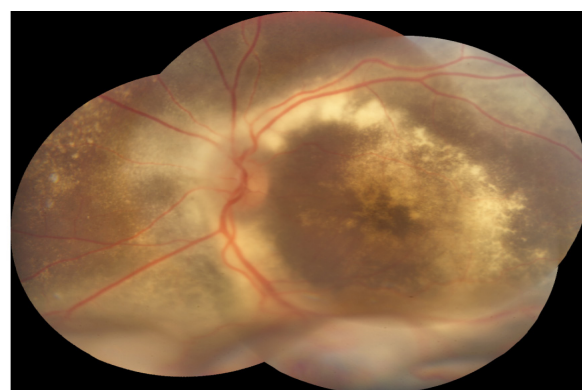

Figure 10: (a) Montage view of Fundus showing hard exudates of Coats' disease

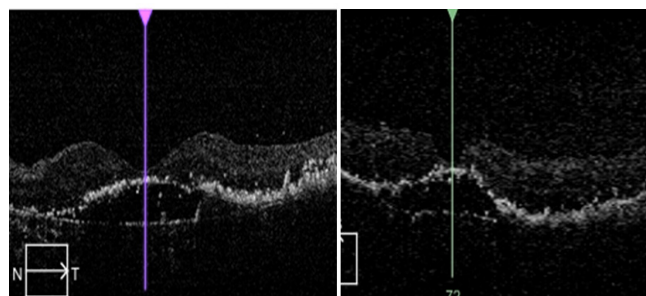

Figure 10: (b) SD-OCT showing hard exudates of Coats' disease

Fundus Photography

This is a traditional method for detecting HEs, characterized by yellow-white lesions with well-defined borders. However, it may not detect subclinical HE.^{1,7}

Optical Coherence Tomography (OCT)

This investigative technique provides high-resolution cross-sectional images of the retina.

Hard exudates are visualised as small, discrete, highly reflective dots within the outer retina, especially in the OPL.^{10,11} Hard exudates exhibit:



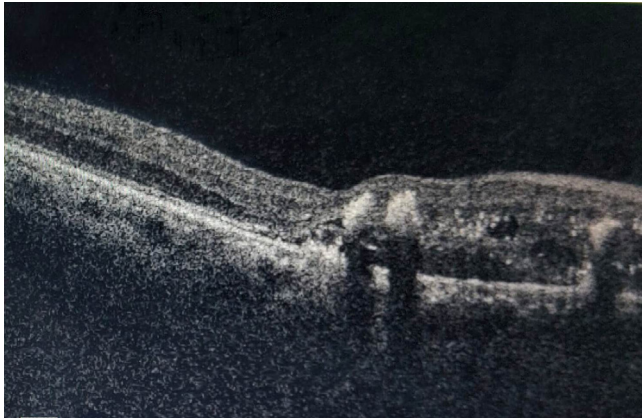

Figure 11: SD-OCT: Macular hard exudates (arrow) showing back scattering (asterisk)

Back scattering

Hard exudates are associated with back shadowing and scattering on Spectral Domain Optical Coherence Tomography (SD-OCT)

Clustering near leakage

Hard exudates are frequently found adjacent to microaneurysms or sites of vascular leakage visible on fluorescein angiography. OCT can detect subclinical HEs and assess their distribution across retinal layers.

Studies support that all patients with HEs on fundus photographs have corresponding highly reflective dots on SD-OCT.⁷

Hyperreflective foci (HRF) measuring $\leq 30 \mu\text{m}$, with reflectivity comparable to the retinal nerve fiber layer and no associated back-shadowing, may indicate activated microglial cells. In contrast, HRF larger than $30 \mu\text{m}$ located in the outer retina, displaying reflectivity similar to the retinal pigment epithelium–Bruch’s membrane complex and accompanied by back-shadowing, are suggestive of hard exudates. Additionally, HRF greater than $30 \mu\text{m}$ found in the inner retina with back-shadowing may represent microaneurysms.

Quantitative Analysis

Advances in imaging have enabled quantitative assessment of HE. Studies have shown that serum lipid levels, particularly low-density lipoprotein (LDL) cholesterol and triglycerides, correlate with the area and volume of HE, suggesting that lipid control may influence HE progression.^{4,7}

MANAGEMENT

Lipid Control

Managing serum lipid levels is essential. Elevated LDL cholesterol and triglycerides have been associated with increased HEs area and central involvement, indicating that lipid-lowering therapies may reduce HEs burden.^{4,8}

Laser Photocoagulation

Focal laser therapy can be employed to target areas of leakage, reducing the risk of HE formation and progression. Laser

photocoagulation in patients with diabetic macular edema and HEs helps prevent further vision loss, but it does not restore or improve existing visual acuity.¹³

Intravitreal Injections

Anti-vascular endothelial growth factor (VEGF) agents and corticosteroids can be used to treat DME, which often accompanies HEs formation.¹³

Monitoring and Follow-up:

Regular monitoring using OCT and fundus photography is vital to assess HEs progression and the effectiveness of treatment strategies.^{1,13}

Anti-Hyperlipidemics (Eg, Fenofibrate)-

Recent studies show that anti-hyperlipidemic drugs like fenofibrate can reduce the progression of DR through its direct lipolytic effects as well as through its pleiotropic effects.

CONCLUSION

This review provides an insight into HEs, which are a significant marker of various retinal pathologies and visual prognosis. Their common mimics offer an understanding of their identification and differentiation. Such knowledge is crucial, as recognizing these features accurately plays a vital role in the diagnosis and management of a wide range of retinal and systemic diseases.

Early detection through advanced imaging techniques and prompt management, including targeted therapies, is essential to prevent vision loss. Continued research into the pathophysiology and treatment of HEs will further enhance visual outcomes.

REFERENCES

1. Retinal Sensitivity over HEs in Diabetic Retinopathy.
2. An Approach to Automatic HE Detection in Retina Color Images by a Telemedicine System Based on the d-Eye Sensor and Image Processing Algorithms
3. HEs | Vagelos College of Physicians and Surgeons
4. Association of serum lipid profile and other systemic risk factors with retinal HEs in diabetic retinopathy
5. Detection of HE using retinal optical coherence tomography (OCT) images - ScienceDirect
6. Semi-automated quantification of HEs in colour fundus photographs diagnosed with diabetic retinopathy
7. Optical coherence tomography characteristics of macular edema and HEs and their association with lipid serum levels in type 2 diabetes - PMC
8. Novel insights into the mechanisms of HE in diabetic retinopathy: Findings of serum lipidomic and metabolomics profiling - PMC
9. Exudative Retinitis (Coats Disease) - StatPearls - NCBI Bookshelf
10. Optical coherence tomographic evaluation of foveal HEs in patients with diabetic maculopathy accompanying macular detachment - PubMed
11. New Method of Quantitative Analysis of HE Using Optical Coherence Tomography: Application in Diabetic Macular Edema - PMC

12. Automated Detection and Differentiation of Drusen, Exudates, and Cotton-wool Spots in Digital Color Fundus Photographs for Early Diagnosis of Diabetic Retinopathy IOVS-06-0996 accepted version - PMC
13. Quantitative evaluation of HEs in diabetic macular edema after short-term intravitreal triamcinolone, dexamethasone implant or bevacizumab injections - PMC
14. Eales Disease: Pathology, Symptoms, and Treatment Approaches - BiologyInsights
15. Fenofibrate and diabetic retinopathy - PMC