

Optic Nerve Head Melanocytoma: The Black Sentinel

Shivani Chaturvedi, Sandeep Saxena*

Department of Ophthalmology, King George's Medical University, Lucknow, Uttar Pradesh, India.

Abstract

Optic nerve head melanocytoma (ONH melanocytoma) is a rare, benign melanocytic tumor arising from the optic disc. Though typically asymptomatic and discovered incidentally during routine fundus examination, its striking jet-black appearance and potential for local complications make it a clinical entity of significant ophthalmic interest. First described by Zimmermann in 1962 as a deeply pigmented, benign melanocytic tumor of the optic disc, ONH melanocytoma demands careful observation due to rare instances of growth, visual dysfunction, and malignant transformation.

Keywords: Optic nerve head melanocytoma, Spectral domain optical coherence tomography, Fundus autofluorescence.

INTRODUCTION

Optic nerve head melanocytoma (ONH melanocytoma) is a rare, benign melanocytic tumor arising from the optic disc. Though typically asymptomatic and discovered incidentally during routine fundus examination, its striking jet-black appearance and potential for local complications make it a clinical entity of significant ophthalmic interest. First described by Zimmermann in 1962 as a deeply pigmented, benign melanocytic tumor of the optic disc, ONH melanocytoma demands careful observation due to rare instances of growth, visual dysfunction, and malignant transformation.¹

Epidemiology and Pathogenesis

Optic nerve head melanocytomas are relatively uncommon lesions, with an estimated prevalence of 1 in 500,000 individuals.² They can occur at any age but are most commonly detected in middle-aged adults with no significant gender predilection.³ The tumor arises from melanocytes of the lamina cribrosa or adjacent choroid and sclera. Though predominantly benign, ONH melanocytomas possess the potential for minor growth over time and, in rare cases, transformation into malignant melanoma.

Histologically, melanocytomas are composed of heavily pigmented, polyhedral melanocytes with small, bland nuclei and abundant melanin granules.⁴ Unlike malignant melanomas, these cells lack mitotic activity and exhibit minimal cytological atypia.

Clinical Features

Patients with optic nerve head melanocytoma are frequently asymptomatic, and the lesion is often detected incidentally during dilated fundus examination. When symptomatic, it can cause Visual field defects, present in 24 to 90% of cases, typically an enlarged blind spot or arcuate defects,⁵ decreased visual acuity, particularly if associated with optic disc edema, subretinal fluid, or compressive optic neuropathy and rarely, spontaneous vitreous hemorrhage or retinal vascular occlusions.⁶

Ophthalmoscopic Appearance

The classic appearance is a dark brown to black, elevated, and velvety lesion involving the optic disc, often extending into the adjacent retina and choroid. The margins are typically feathery or indistinct at the edges, giving it a characteristic appearance that distinguishes it from juxtapapillary choroidal melanomas.⁷

Address for correspondence: Sandeep Saxena

Department of Ophthalmology, King George's Medical University, Lucknow, Uttar Pradesh, India.

E-mail: sandeepsaxena2020@yahoo.com

© UPJO, 2025 Open Access This article is licensed under a Creative Commons Attribution 4.0 International License, which permits use, sharing, adaptation, distribution and reproduction in any medium or format, as long as you give appropriate credit to the original author(s) and the source, provide a link to the Creative Commons licence, and indicate if changes were made. The images or other third party material in this article are included in the article's Creative Commons licence, unless indicated otherwise in a credit line to the material. If material is not included in the article's Creative Commons licence and your intended use is not permitted by statutory regulation or exceeds the permitted use, you will need to obtain permission directly from the copyright holder. To view a copy of this licence, visit <https://creativecommons.org/licenses/by-nc-sa/4.0/>.



UP JOURNAL OF OPHTHALMOLOGY

An Official Journal of Uttar Pradesh State Ophthalmological Society,
UPSOS (Northern Ophthalmological Society, NOS)

p-ISSN: 2250-1916

DOI: 10.56692/upjo.2025130104

How to cite this article: Chaturvedi S, Saxena S. Optic Nerve Head Melanocytoma: The Black Sentinel. UP Journal of Ophthalmology. 2025;13(1): 21-23.

Received: 12-01-25, **Accepted:** 20-03-25, **Published:** 30-04-25

Diagnostic Imaging

Fundus photography remains the initial modality for documentation and monitoring of lesion size and characteristics (Figure 1).

Optical coherence tomography (OCT) reveals a dome-shaped, hyperreflective mass over the optic nerve head with associated shadowing due to dense pigmentation.⁸ Adjacent retinal edema or subretinal fluid may occasionally be visualized (Figure 2).

Fundus autofluorescence shows ONH melanocytomas as sharply defined, intensely hypofluorescent areas on fundus autofluorescence due to dense melanin-blocking background signals. Surrounding subretinal fluid, hemorrhage, or disc edema may show altered autofluorescence patterns. Unlike choroidal melanomas, melanocytomas lack lipofuscin-related hyperautofluorescence, aiding in their differentiation (Figure 3).

B-scan ultrasonography shows an elevated, acoustically hollow, or moderately reflective lesion confined to the optic nerve head without extrascleral extension.⁹

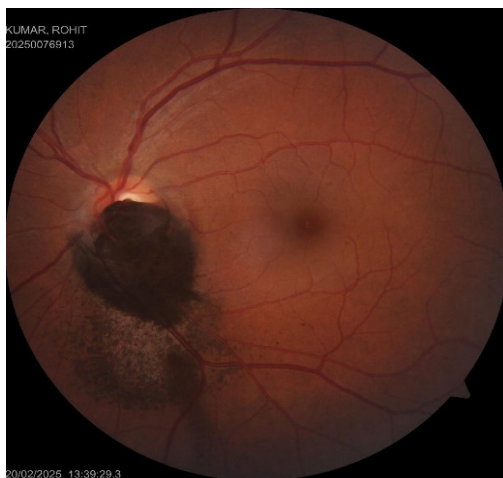

Figure 1: Fundus photograph showing a black, elevated optic nerve head melanocytoma with feathery and indistinct margins.

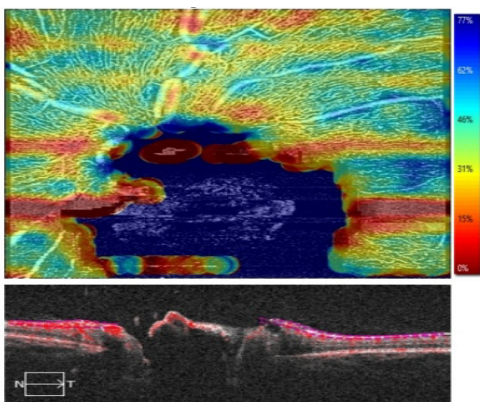

Figure 2: Optical coherence tomography showing a dome-shaped, hyperreflective mass over the optic nerve head with posterior shadowing

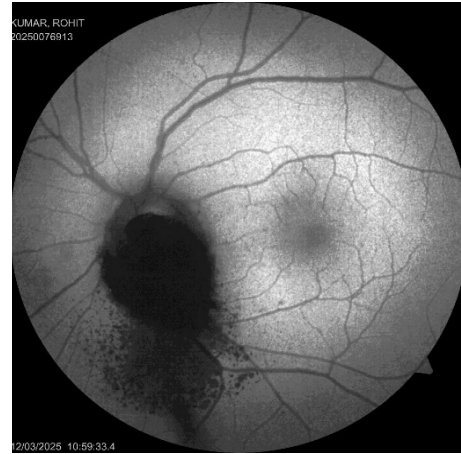

Figure 3: Fundus autofluorescence image showing a sharply demarcated, intensely hypofluorescent lesion consistent with an optic nerve head melanocytoma.

Fluorescein angiography (FA) demonstrates hypo-fluorescence due to dense pigmentation throughout all phases, although late staining of adjacent disc tissue may be seen in cases with optic disc edema or leakage.¹⁰

Differentiating ONH melanocytoma from other pigmented optic disc lesions such as choroidal melanoma, optic disc nevus, optic nerve head drusen or hemorrhagic lesion is crucial. Key distinguishing features include lesion pigmentation, margins, associated subretinal fluid, and growth behavior.

Management and Prognosis

Since most ONH melanocytomas are benign and asymptomatic, conservative observation with periodic follow-up is the standard of care. Recommended follow-up includes baseline fundus photography and annual examination to monitor for growth, subretinal fluid, or secondary complications.

Intervention or closer surveillance in optic nerve head melanocytoma is indicated in specific situations, including documented lesion growth, which occurs in approximately 10 to 15% of cases. Additional concerns prompting more intensive follow-up include progressive visual field loss, the development of subretinal fluid or retinal hemorrhage, and the rare possibility of malignant transformation, reported in less than 2% of cases.¹¹ In cases of confirmed malignant transformation or progressive vision-threatening complications, enucleation or radiotherapy may be considered.

CONCLUSION

Optic nerve head melanocytoma, while rare and benign, occupies an important place in ophthalmic practice due to its dramatic appearance and potential for subtle complications. A high index of suspicion, careful multimodal imaging, and vigilant follow-up are paramount for managing this “black sentinel” of the optic disc. Fortunately, with appropriate observation, most patients retain excellent long-term visual outcomes.

REFERENCES

1. Zimmermann LE. Melanocytoma of the optic disc. *Am J Ophthalmol.* 1962;54:647–57.
2. Shields JA, Demirci H, Mashayekhi A, et al. Melanocytoma of the optic disk: a review. *Surv Ophthalmol.* 2006;51(2):93–104. doi:10.1016/j.survophthal.2005.12.003
3. George ND, Saeed MU, Madhu T, et al. Optic disc melanocytoma in childhood: a case report. *Br J Ophthalmol.* 2002;86(2):217–8. doi:10.1136/bjo.86.2.217
4. Williams AT, Font RL. Optic disk melanocytoma: a clinicopathologic study of 16 cases. *Arch Ophthalmol.* 1976;94(4):450–6. doi:10.1001/archophth.1976.03910030462002
5. Shields JA, Shields CL. *Intraocular Tumors: An Atlas and Textbook.* 3rd ed. Philadelphia, PA: Wolters Kluwer; 2016.
6. Gologorsky D, Shields CL, Marr BP, et al. Vitreous seeding from optic disk melanocytoma. *Ophthalmology.* 2011;118(11):2247.e1–4. doi:10.1016/j.ophtha.2011.05.021
7. Gass JD. Problems in the differential diagnosis of choroidal nevi and malignant melanomas. *Am J Ophthalmol.* 1977;83(3):299–323.
8. Mrejen S, Finger PT. Optical coherence tomography imaging of optic disc melanocytoma. *Br J Ophthalmol.* 2013;97(1):26–31. doi:10.1136/bjophthalmol-2012-302216
9. Harbour JW, Brownstein S. Malignant transformation of an optic disk melanocytoma. *Am J Ophthalmol.* 1996;122(3):428–9. doi:10.1016/S0002-9394(14)72008-7
10. Dunphy EB, Jakobiec FA. Fluorescein angiography of melanocytoma of the optic disc. *Br J Ophthalmol.* 1979;63(8):537–43. doi:10.1136/bjo.63.8.537
11. Shields CL, Shields JA, Eagle RC Jr, et al. Malignant melanoma arising from an optic disk melanocytoma. *Arch Ophthalmol.* 1994;112(3):412–8. doi:10.1001/archophth.1994.01090150102030.